



the Journal of
Ophthalmic
Photography

Vol. 5, No 2 Nov., 1982

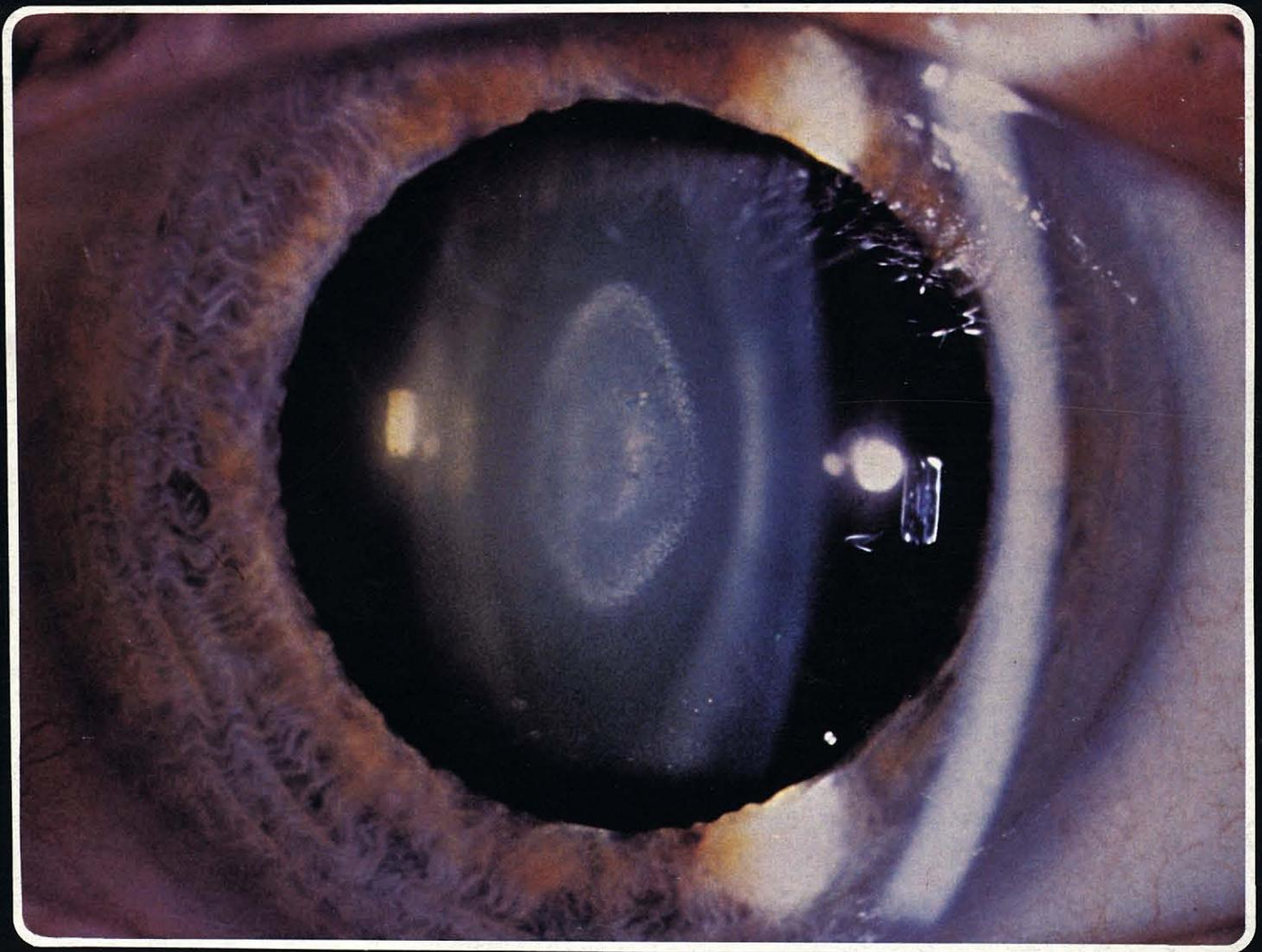



the Journal of Ophthalmic Photography

CONTENTS

	<i>Page</i>
EDITOR	
Don Wong, R.B.P., F.O.P.S. Department of Ophthalmology Cabrin Medical Center 227 East 19th Street New York, NY 10003 (212)725-6901	
ASSOCIATE EDITOR	
Kenneth E. Fong Ophthalmic Diagnostic Center Cornell Ophthalmology Associates 515 East 71st Street New York, NY 10021 (212)472-4540	
ASSISTANT EDITORS	
Marlene Fishman Television Ophthalmoscopy Rm. B19 Illinois Eye & Ear Infirmary 1855 West Taylor Street Chicago, ILL 60612	
Lawrence M. Merin, R.B.P., Director Medical & Ophthalmic Photography Riverside Community Hospital 4445 Magnolia Avenue Riverside, CA 92501	
EDITORIAL REVIEW BOARD	
Earl Choromokos, F.O.P.S. John Johnson, F.O.P.S. Ron Kacizak William Ludwick, F.O.P.S. Terrance L. Tomer, F.O.P.S.	
MEDICAL ADVISOR	
Barrett G. Haik, M.D.	
PRODUCTION STAFF	
Dorothy A. Fong, C.O.A.	
FEATURES:	
Letter to the Editor Milton Flocks, M.D.	4
Development of the Kowa Advanced Photo Slit Lamp with fully automatic exposure control C. Koicke and S. Kanagmi	6
Stereoscopic projection of fundus photographs—an inexpensive and portable technique P. J. Barry and M. W. Neider	10
Strabismus and eye plastic photography W. Shields and H. Pulschen	29
HEALTH SCIENCES PHOTOGRAPHY:	
Umbra, Penumbra L. M. Merin	26
OPHTHALMIC PHOTOGRAPHY INSIGHTS:	
Lens Cleaning T. C. VanCader and M. Fishman	17
CASE PRESENTATION:	
Retained Intraocular Foreign Body K. E. Fong, M. E. Smith, and D. J. Coleman ..	22
INDEX TO ADVERTISERS:	36
COVER CREDIT:	
"Congenital Cataract" Dorothy A. Fong, C.O.T. The Long Island College Hospital Brooklyn, N.Y.	